SPINAL CORD INJURY QUICK RESPONSE CARD:
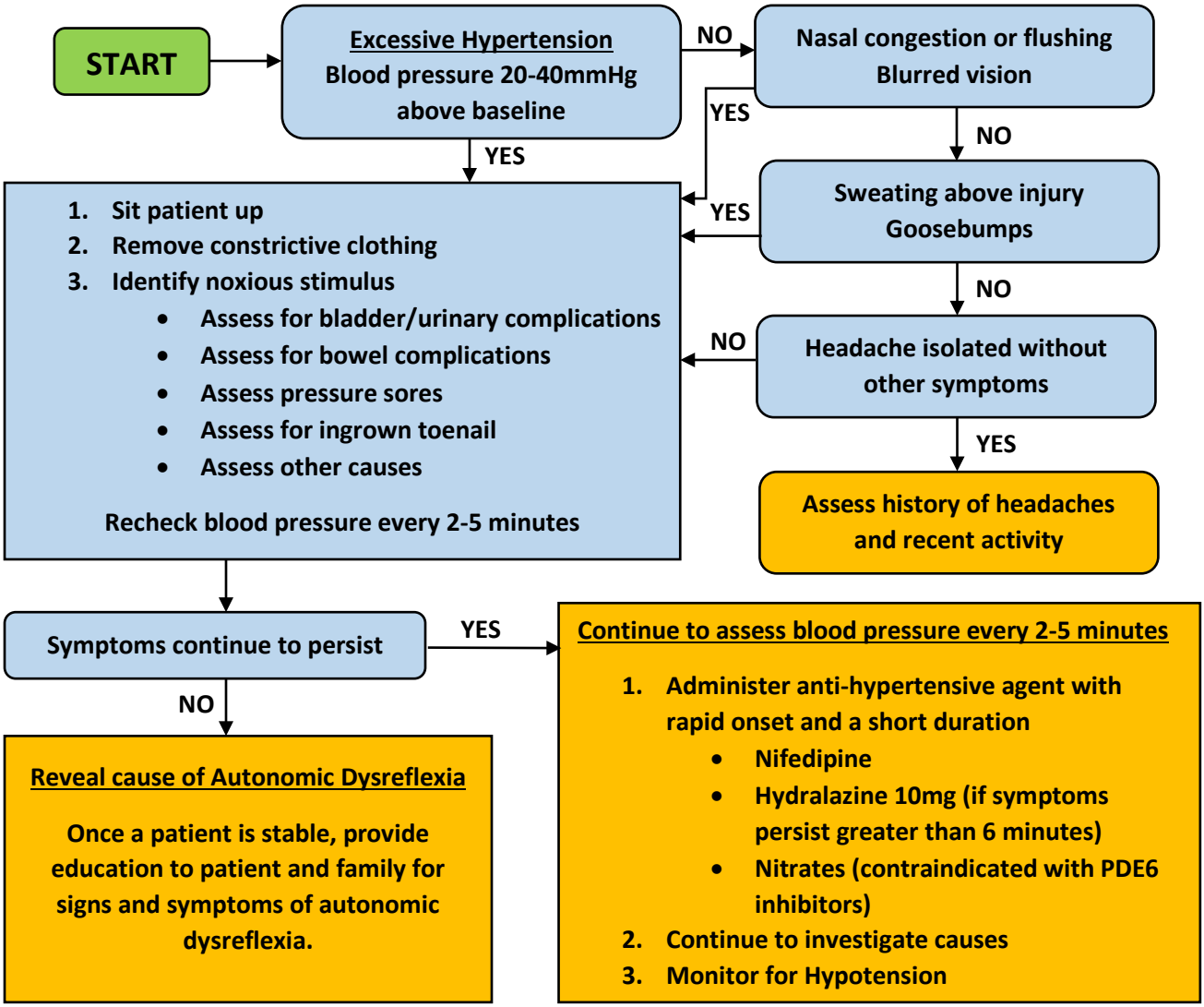
PATIENT WITH HISTORY OF T6 AND ABOVE SPINAL CORD INJURY PRESENTS WITH HEADACHE